

*Publisher's version*

Authors: Päiväniemi Outi E, Maasilta Paula K, Vainikka Tiina LS, Alho Hanni S, Karhunen Pekka J, Salminen Ulla-Stina

Name of article: Local C-Reactive Protein Expression in Obliterative Lesions and the Bronchial Wall in Posttransplant Obliterative Bronchiolitis

Year of publication: 2009

Name of journal: Mediators of Inflammation

Volume: 2009

Number of issue: 510254

Pages: 1-7

ISSN: 1466-1861

Discipline: Medical and Health sciences / Internal Medicine

Language: en

School/Other Unit: School of Medicine

URL: <http://www.hindawi.com/journals/mi/2009/510254/>

URN: <http://urn.fi/urn:nbn:uta-3-723>

DOI: <http://dx.doi.org/10.1155/2009/510254>

All material supplied via TamPub is protected by copyright and other intellectual property rights, and duplication or sale of all part of any of the repository collections is not permitted, except that material may be duplicated by you for your research use or educational purposes in electronic or print form. You must obtain permission for any other use. Electronic or print copies may not be offered, whether for sale or otherwise to anyone who is not an authorized user.

## Research Article

# Local C-Reactive Protein Expression in Obliterative Lesions and the Bronchial Wall in Posttransplant Obliterative Bronchiolitis

**Outi E. Päiväniemi,<sup>1,2</sup> Paula K. Maasilta,<sup>1</sup> Tiina L. S. Vainikka,<sup>1</sup> Hanni S. Alho,<sup>1</sup> Pekka J. Karhunen,<sup>3,4</sup> and Ulla-Stina Salminen<sup>1</sup>**

<sup>1</sup>Department of Cardiothoracic Surgery, Helsinki University Hospital, P.O. Box 340, 00029 Helsinki, Finland

<sup>2</sup>Department of Orthopedics and Traumatology, Tampere University Hospital, P.O. Box 2000, 33521 Tampere, Finland

<sup>3</sup>School of Medicine, Tampere University, 33104 Tampere, Finland

<sup>4</sup>Research Unit, Centre of Laboratory, Tampere University Hospital, P.O. BOX 2000, 33521 Tampere, Finland

Correspondence should be addressed to Outi E. Päiväniemi, outi.paivaniemi@uta.fi

Received 18 January 2009; Accepted 26 March 2009

Recommended by Oreste Gualillo

The local immunoreactivity of C-reactive protein (CRP) was studied in a heterotopic porcine model of posttransplant obliterative bronchiolitis (OB). Bronchial allografts and control autografts were examined serially 2–28 days after subcutaneous transplantation. The autografts stayed patent. In the allografts, proliferation of inflammatory cells ( $P < .0001$ ) and fibroblasts ( $P = .02$ ) resulted in occlusion of the bronchial lumens ( $P < .01$ ). Influx of CD4+ ( $P < .001$ ) and CD8+ ( $P < .0001$ ) cells demonstrated allograft immune response. CRP positivity simultaneously increased in the bronchial walls ( $P < .01$ ), in macrophages, myofibroblasts, and endothelial cells. Local CRP was predictive of features characteristic of OB ( $R = 0.456$ – $0.879$ ,  $P < .05$ – $P < .0001$ ). Early obliterative lesions also showed CRP positivity, but not mature, collagen-rich obliterative plugs ( $P < .05$ ). During OB development, CRP is localized in inflammatory cells, myofibroblasts and endothelial cells probably as a part of the local inflammatory response.

Copyright © 2009 Outi E. Päiväniemi et al. This is an open access article distributed under the Creative Commons Attribution License, which permits unrestricted use, distribution, and reproduction in any medium, provided the original work is properly cited.

## 1. Introduction

Posttransplant obliterative bronchiolitis (OB) is the major cause of lung allograft dysfunction and late mortality among lung allograft recipients [1]. The registry data indicates that, 5 years after transplantation, 45% of recipients had developed OB [1]. OB is a manifestation of chronic allograft rejection with histopathological features that include subepithelial inflammation, epithelial cell injury, and excessive fibroproliferation, resulting in permanent obliteration of small airways [2]. Long-term success in lung transplantation will only be possible when there is better understanding of the molecular and cellular mechanisms of OB and better strategies for its treatment.

C-reactive protein (CRP) is an acute-phase protein that is predominantly synthesized by hepatocytes in response to inflammation, infection, and tissue damage [3, 4]. Extra-

hepatic synthesis of CRP was first described in human peripheral blood lymphocytes [5]. Expression in human neurons [6], carotid arterial endothelial cells [7], normal vascular tissue [8], coronary artery smooth muscle cells [9, 10], atherosclerotic plaques [11, 12], and adipocytes [13] has also been reported. In the human respiratory tract, epithelial cells in nasal polyps express CRP [14], as do alveolar macrophages in lung tissue [15].

CRP is used as a clinical marker of acute systemic inflammation. Pulmonary diseases with inflammatory features raise the serum CRP level [16, 17], and there is also evidence of local pulmonary CRP synthesis [18]. Since OB has inflammatory features, we hypothesized that local CRP production could occur in posttransplant OB development. To investigate this hypothesis, we conducted a detailed CRP expression analysis in our porcine model of posttransplant OB [19].

## 2. Materials and Methods

**2.1. Experimental Model.** Bronchial segments were transplanted subcutaneously in 11 random-bred unrelated domestic pigs, each weighing 20 kg. The animals received humane care in compliance with the "Principles of Laboratory Animal Care" (NIH publication Vol 25, No. 28 revised 1996) and with all specific national legislation. The protocol was approved by the institution's Committee for Animal Research and by the South Finland Provincial Administration. Special attention was given to anesthesia and pain relief during surgical procedures.

Animals were anesthetized for surgical procedures as described previously [20] and euthanized with high-dose intravenous sodium pentobarbital at the end of the follow-up. The donor left caudal pulmonary lobe was removed for preparation of implants. A series of bronchial segments, 1.5 cm in length, were subcutaneously transplanted into the ventral side of each recipient. In addition to 6 animals with allograft implants, 5 animals received autograft controls. A total of 190 samples were harvested through small incisions on follow-up days 2, 4, 7, 9, 11, 14, 17, 21 and 28. A portion of each sample (two-thirds) was formalin-fixed and embedded in paraffin, and the rest (one-third) was snap-frozen in liquid nitrogen and stored at  $-7^{\circ}\text{C}$  until use.

**2.2. Histology and Immunocytochemistry.** The formalin-fixed sections ( $4\mu\text{m}$ ) were mounted on Vectabond-coated slides (Vector Labs. Ltd., Peterborough, UK) and processed for histology (hematoxylin and eosin) and immunocytochemistry. Monoclonal mouse antipig antibodies (Sigma Chemical, St. Louis, MO, USA) against vimentin (1 : 1000)  $\alpha$ -smooth muscle cell actin ( $\alpha$ -SMA) (1 : 16 000) were used as described previously [21], along with standard avidin-biotin-peroxidase techniques [22].

The Frozen sections,  $4\mu\text{m}$  thick, were cut and air-dried onto silane-coated slides, fixed in acetone at  $-20^{\circ}\text{C}$  for 10 minutes and stored at  $-20^{\circ}\text{C}$  until use. The 3-layer indirect immunoperoxidase method and monoclonal mouse antibodies detecting swine CD4 and CD8 (VMRD Inc., Pullman, Wash, USA) were used in addition to mouse monoclonal antibodies against human monocytes/macrophages (Oxford Biomarketing, Oxford, UK), also reactive with porcine macrophages, and against human CRP (Abcam Ltd., Cambridge, UK) (1 : 600), also reactive with porcine CRP, as described previously [23]. As a control, nonspecific mouse IgG (Dako A/S, Glostrup, Denmark) was used to stain all sections by an identical protocol.

**2.3. Microscopic Assessment.** Assessments were performed on 3 separate bronchi from each sample when available. Epithelial loss, luminal obliteration, bronchial wall fibrosis (a pathological increase in connective tissue composed of fibroblasts and extracellular matrix), and inflammation (the number of infiltrating inflammatory cells in the tissue) were graded on a semiquantitative scale. The scale, using scores ranging from 0 to 3, was as follows: 0 = no alteration, 1 = mild alteration, 2 = moderate alteration (pathological

alterations equal to normal tissue), and 3 = severe alteration (pathological changes predominant).

CD4+ cells, CD8+ cells, and macrophages were counted in 3 high-power visual fields for each bronchus that was assessed. The percentages of CRP-positive cells in the epithelium and the obliterative plug were counted separately, and the staining intensity was graded on a scale from 0 to 3, where 0 = negative; 1 = positive cells showing weak staining; 2 = more intense and/or irregular staining; 3 = intense, uniform staining. The CRP index was calculated by multiplying the percentage of CRP-positive cells by the CRP staining intensity score, a method we previously used to assess cyclo-oxygenase expression [20]. CRP-positive cells in the bronchial wall were assessed on a scale from 0–3 based on the intensity of immunocytochemical staining and the number of positive cells.

**2.4. Statistics.** All data are expressed as the mean  $\pm$  standard error (SEM). The Mann-Whitney U-test, Z adjusted for ties (Statistica v.5.1, StatSoft Inc., Tulsa, OKla, USA), was used for statistical analysis, with  $P \leq .05$  considered statistically significant. Spearman's rank correlation served for correlation analysis.

## 3. Results

**3.1. Histology.** On posttransplant day 2, ischemic damage to the airway epithelium was moderate both in the autograft controls (grade  $1.8 \pm 0.3$ ) and in the bronchial allografts (grade  $1.7 \pm 0.2$ ). Rapid recovery to normal respiratory epithelium (94%;  $P < .0001$ ) occurred in the autografts within 7 days. In allografts, temporary and partial recovery on day 4 (grade  $0.7 \pm 0.2$ ) turned to rapid loss of the epithelial cells with grade  $2.5 \pm 0.1$  on day 7, when a significant difference ( $P < .001$ ) was apparent compared to autografts; at this time, most of the preserved epithelium comprised the pure basal cell layer (88%;  $P < .0001$ ) in allografts.

Inflammation in the bronchial wall remained low grade in the autografts (Figure 1). In allografts, the number of inflammatory cells gradually increased, and there was a significant difference compared to autografts from day 4 ( $P < .0001$ ) on. The onset of fibroproliferation in the bronchial wall paralleled the increase in inflammation grade, and fibroproliferation was significantly different in allografts compared to autografts by day 11 ( $P = .02$ ) (Figure 1). Obliterative lesions gradually occluded the bronchial lumens in allografts, showing a significant difference from autografts from day 7 ( $P < .01$ ) on (Figure 1). Severe remodeling of the bronchial allografts occurred, while autografts stayed patent with functioning mucus glands.

**3.2. Immunocytochemistry.** Fibroblasts showed positive staining for vimentin and  $\alpha$ -SMA both in the bronchial wall and in the obliterative lesions. Intense positivity for  $\alpha$ -SMA was evident in newly formed obliterative plugs, but not in the mature, collagen-rich, scar-like lesions.

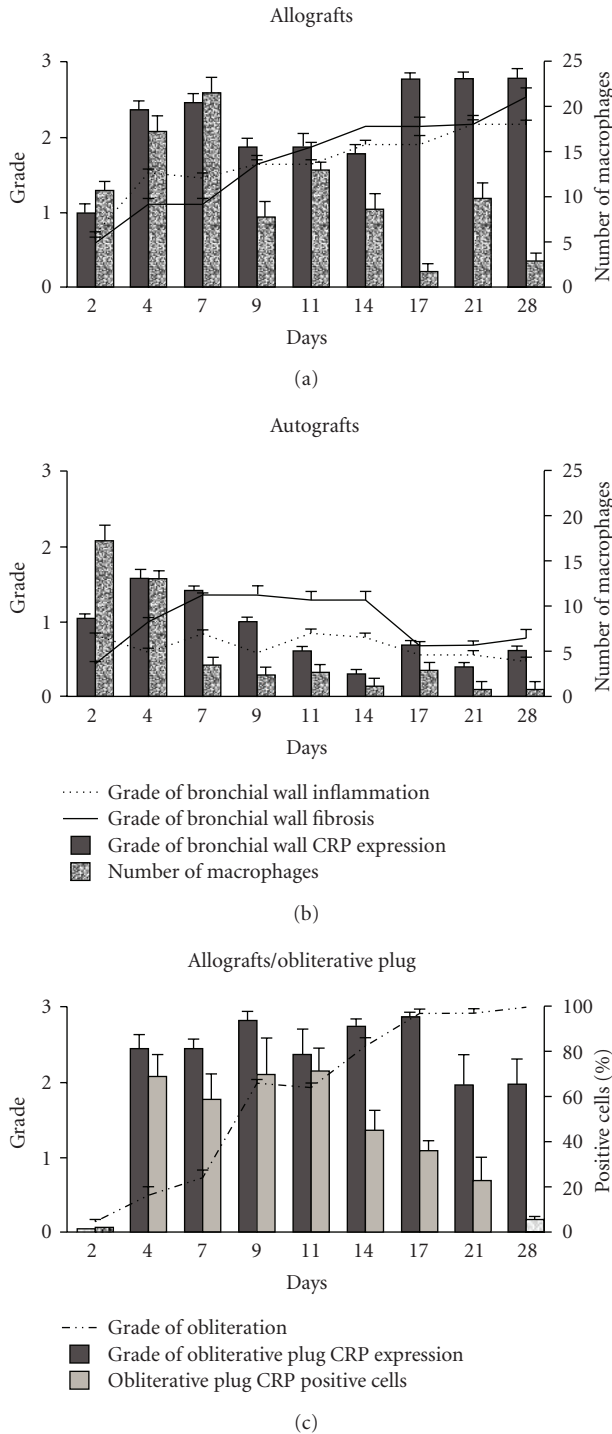

FIGURE 1: Bronchial wall alterations in bronchial allografts and autografts and alterations in the obliterative plug. Variables determining the histological grade of inflammation and fibrosis of the bronchial wall are given for bronchial allografts and autograft controls together with the intensity of immunocytochemistry against CRP, all on a scale from 0–3. In addition, the number of macrophages (MP) in the bronchial wall is given for allografts and autografts. Cells are counted per high power visual field. The histological grade of luminal obliteration (0–3) is given for allografts together with the percentage of cells positive for CRP in the obliterative plug and with the intensity score of the staining. Autografts remained patent with no observed obliterative plugs.

In the bronchial wall of the control autografts, a few CD4+ and CD8+ cells were observed throughout follow-up. An influx of CD4+ and CD8+ cells with CD8+ cell predominant indicated an immune response in the bronchial allografts that was significantly different from autografts from day 4 onward (Table 1). The number of macrophages was highest during the initial ischemic injury and at the onset of the immune response; macrophages were present in greater numbers from day 7 ( $P < .0001$ ) onward in allografts, showing a statistically significant difference also on days 9 ( $P < .0001$ ), 11, 14, 21, and 28 (Figure 1).

During the initial ischemic damage on follow-up day 2, 57% of the respiratory epithelial cells in the autografts and 48% in the allografts expressed CRP. The CRP staining intensities were  $2.76 \pm 0.2$  and  $2.0 \pm 0.2$ , and the CRP indexes were  $151 \pm 22$  and  $103 \pm 20$ , respectively. CRP expression rapidly decreased in parallel with epithelial damage in the allografts: 16% ( $P < .0001$ ) of preserved cells had a CRP staining intensity of  $0.9 \pm 0.5$  ( $P < .01$ ) and a CRP index of  $46 \pm 31$  ( $P < .001$ ) on day 7. Moderate to intense epithelial expression of CRP was observed throughout follow-up in the recovered respiratory epithelium of autografts.

CRP expression was observed in all implants in the bronchial wall during initial ischemic damage, and then decreased in the autografts. In contrast, expression rapidly increased in the bronchial allografts (Figure 1). A statistical difference between autografts and allografts was reached on follow-up day 9 ( $P < .01$ ). Expression was not only first predominantly observed in macrophages (Figure 1), but also observed in myofibroblasts and endothelial cells (Figure 2). While the number of macrophages decreased towards the end of follow-up, the intensity of their staining increased as did endothelial CRP immunoreactivity. Positive myofibroblasts counted a minority and were observed at the beginning of follow-up. Correlation analysis showed that the grade of CRP staining intensity in the bronchial wall on follow-up days 14, 17, 21, and 28 appeared to be correlated with and predictive of bronchial wall fibroproliferation and luminal obliteration (Table 2). These are all features that are characteristic of OB.

In the early obliterative lesions, the majority of cells including fibroblasts, inflammatory cells, and endothelial cells showed CRP-positivity with  $\geq 2.0$  intensity scores (Figure 1). After day 11, when 72% of the cells in the obliterative plug were CRP-positive, the percentage of cells expressing CRP rapidly decreased. The calculated CRP index was  $175 \pm 38$  in the early obliterative lesions on day 4, but only  $18 \pm 4$  in the mature, collagen-rich plugs on day 28. There was a statistically significant difference in the percentage of positive cells and in the CRP index on day 9 compared to day 17 as well on day 14 compared to day 28 ( $P < .05$ ). The controls stained negative.

#### 4. Discussion

This study shows that CRP is expressed in the bronchial wall and in obliterative lesions predominantly not only by macrophages but also by myofibroblasts and endothelial cells

TABLE 1: Immune cell influx in bronchial autografts and allografts. An early influx of CD4+ and CD8+ cells with CD8+ cell predominance indicates an immune response in the bronchial allografts.

Follow-up day	Autografts		Allografts	
	CD4+ cells	CD8+ cells	CD4+ cells	CD8+ cells
2	1.4 ± 0.2	2.9 ± 0.4	2.6 ± 0.5	<sup>1</sup> 4.4 ± 0.5
4	5.5 ± 3.2	8.6 ± 1.5	<sup>2</sup> 30.7 ± 4.4	<sup>3</sup> 37.7 ± 3.7
7	9.2 ± 1.0	12.1 ± 1.7	<sup>3</sup> 30.4 ± 3.2	<sup>3</sup> 61.3 ± 4.7
9	4.0 ± 0.6	5.6 ± 0.6	<sup>3</sup> 60.9 ± 3.9	<sup>3</sup> 68.9 ± 5.0
11	8.1 ± 0.9	11.2 ± 1.4	<sup>3</sup> 46.2 ± 3.6	<sup>3</sup> 84.4 ± 5.3
14	8.5 ± 1.1	11.0 ± 1.5	<sup>3</sup> 57.5 ± 5.4	<sup>3</sup> 72.3 ± 6.2
17	3.1 ± 0.7	5.8 ± 0.9	<sup>3</sup> 43.9 ± 4.5	<sup>3</sup> 55.4 ± 5.2
21	6.3 ± 0.9	8.0 ± 0.9	<sup>3</sup> 63.7 ± 5.2	<sup>3</sup> 76.4 ± 5.6
28	6.7 ± 0.9	8.4 ± 0.6	<sup>3</sup> 57.1 ± 8.4	<sup>3</sup> 63.9 ± 5.6

<sup>1</sup>P < .05, <sup>2</sup>P < .001, <sup>3</sup>P < .0001.

TABLE 2: Correlations (R) to the grade of bronchial wall CRP. R is given for assessment points with statistical significance ( $P < .05$ ). The grade of CRP expression in the bronchial wall turned out to correlate to the inflammatory alterations and bronchial remodeling processes. Correlations are given from the follow-up day 14 onward. On the follow-up day 14 onward, grade of CRP expression was significantly ( $P < .0001$ ) more intense in allografts than in autografts.

Mural inflammation	CRP/day 14	CRP/day 17	CRP/day 21	CRP/day 28
day 14	0.658			
day 17	0.823	0.900		
day 21	0.834	0.522	0.720	
day 28	0.879	0.590	0.693	0.716
N of CD4+ cells	CRP/day 14	CRP/day 17	CRP/day 21	CRP/day 28
day 14	0.764			
day 17	0.663	0.815		
day 21	0.480	0.532	0.669	
day 28	0.456	0.516	0.595	0.551
N of CD8+ cells	CRP/day 14	CRP/day 17	CRP/day 21	CRP/day 28
day 14	0.487			
day 17	0.741	0.874		
day 21	0.568	0.600	0.672	
day 28	0.528	0.475	0.689	0.591
Mural fibrosis	CRP/day 14	CRP/day 17	CRP/day 21	CRP/day 28
day 14	0.739			
day 17		0.864		
day 21	0.525	0.737	0.804	
day 28	0.642	0.926	0.841	0.747
Luminal obliteration	CRP/day 14	CRP/day 17	CRP/day 21	CRP/day 28
day 14	0.845			
day 17	0.795	0.797		
day 21	0.813	0.810	0.875	
day 28	0.811	0.848	0.868	0.870

in posttransplant OB development. Local CRP expression was previously observed in respiratory epithelial cells [14, 24] and in alveolar macrophages [15, 25]. To our knowledge, this is the first report of CRP expression in pulmonary fibroblasts and endothelial cells in the lung.

In our porcine model, OB developed invariably in allografts, while autografts stayed patent, as expected [19,

26]. The histological changes were similar to those seen in human OB [2, 27] and in rodent models [28, 29]. Neovascularization is rapid in the implants [19]; thus, the initial ischemic injury totally recurred within one week in autografts. In addition, partial recovery prior to onset of the immune response was also observed in the allografts. The influx of CD4+ and CD8+ cells was indicative of the



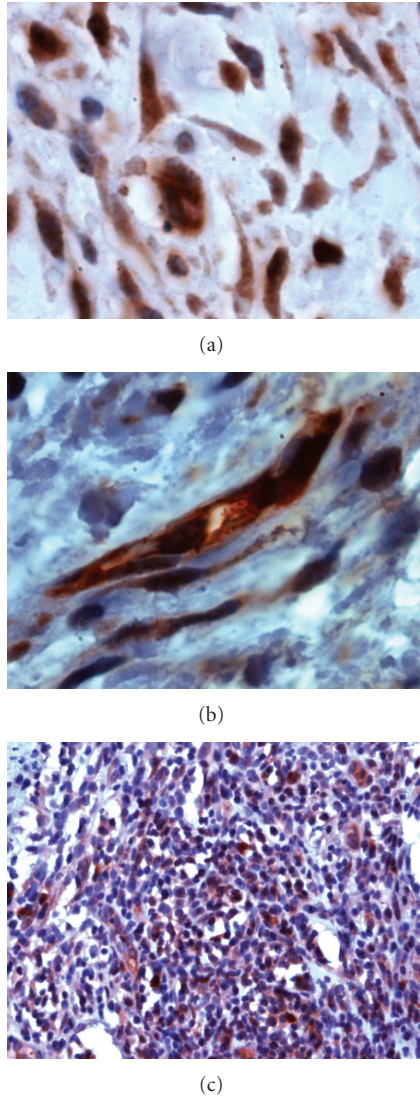

FIGURE 2: Bronchial wall alterations in bronchial allografts. Macrophages, fibroblasts (a) and endothelial cells (b) stained positive for CRP in the bronchial wall. CRP positivity was abundant in fresh obliterative plugs on the follow-up day 11 (c). Immunocytochemistry against CRP: hematoxylin counterstaining, original magnification 100x objective (a, b), and 20x objective (c).

cell-mediated immune response [30]. Vimentin and  $\alpha$ -SMA positivity indicated myofibroblasts in the fibroproliferatory stage both in the bronchial wall and in the obliterative lesions [31] and macrophages stained positive with specific immunocytochemistry.

CRP expression has previously been reported in cortical tubules and glomerular cells in rejecting kidneys [32]. Measurement of urine CRP in renal transplant recipients is considered a useful tool in the diagnosis of early allograft rejection [33]. CRP also has properties to serve as a sensitive marker of lung injury [25]. However, our study does not support the use of CRP measurement in the lavation fluid as an early marker of OB, because local CRP is also expressed in human lungs in other inflammatory conditions in response

to inflammatory stimuli [24, 34]. Similarly, in our study autografts constantly produced CRP in the respiratory epithelium. This probably occurred initially as a response to the ischemic operative injury and later on as a response to the constantly increasing pressure inside the bronchial implants due to intraluminally secreted mucus. We suggest that the epithelial expression of CRP in autografts is characteristic of this model. This was also previously observed in induced nitric oxide synthase and nitrotyrosine expression [35].

Paralleling the immune response in allografts, we observed CRP expression in the bronchial wall in macrophages and also in myofibroblasts and endothelial cells. Alveolar macrophages are known to express CRP [15]. CRP expression has previously been observed also in endothelial cells [7] and smooth muscle-like cells [9, 10]. In the present study, the intensity of staining increased during follow-up in macrophages and endothelial cells, but was observed only in early myofibroblasts as previously in smooth muscle-like cells [7] and in early fibrous plaques [36]. At the end of the follow-up macrophages stained intensely, as did the endothelium of the numerous capillaries. The grade of CRP intensity in the bronchial wall correlated with and was predictive of further inflammation, the number of CD4+ and CD8+ cells, and fibroproliferation, including obliteration of the bronchial lumen. All of these features are characteristic of OB [37]. In autografts, mural CRP production was turned off. However, CRP expression was observed in autografts during the first days of follow-up, when ischemic damage recurred, and subsequent inflammation was established. Endothelial CRP production has been reported in human carotid arteries [7] and in the aorta [38], but it has not previously been reported in lung tissue or in cases of lung allograft rejection. In this study, CRP expression coincided with the remodeling process and with bronchial wall inflammation as it has previously been reported to associate with the progression of atherosclerosis in coronary arteries [36].

Inflammatory cytokines interleukines (ILs) 1 and 6 are stimulatory, but tumor necrosis factor (TNF) is an inhibitory cytokine for the liver synthesis of CRP [39]. Local CRP expression is also thought to be a response to inflammatory cytokines [9] which regulate the immune cascade in lung allograft rejection. In renal tubular epithelial cells, TNF- $\alpha$  does not stimulate local CRP expression [32], but in human pulmonary epithelial cells, CRP is synthesized in response to cytokines IL6, TNF- $\alpha$ , interferon  $\gamma$ , and IL1 $\beta$  [24]. Adipocytes are also shown to produce CRP under the influence of IL6 and TNF- $\alpha$  [13]. Casals et al. suggested that CRP could modulate lung inflammation by decreasing the production of TNF- $\alpha$  in alveolar macrophages [25]. We have previously studied TNF- $\alpha$  in our model of OB [40]. In the bronchial wall its expression paralleled the immunoreactivity of CRP. TNF- $\alpha$  expression seems to decline prior to that of CRP during obliterative airway disease development. This might be a consequence of stimulating influence of the TNF- $\alpha$  on CRP expression.

In the early obliterative plug, CRP positivity was observed in the majority of cells. In the mature plug expression declined significantly. Thus, as in atherosclerotic

lesions [38], local CRP in the obliterative plaque contributes with plaque activity. In maturing carotid artery plaques, CRP expression is evident in inflammatory cells as well as in the endothelial cells of newly formed microvessels [7]. Our study found CRP expression in early obliterative plugs, but not in the mature, scar-like lesions, in which the existence of  $\alpha$ -SMA was also not expressed. The most intense CRP expression was observed during the accelerated inflammatory phase. Thus, it seems that CRP in obliterative plugs is a local inflammatory response, as in atherosclerotic lesions [38].

Inhibition of complement activation in OB development seems to have beneficial effects on graft survival [41]. There is evidence that CRP limits excessive complement activation [42] and reduces complement-mediated damage to host tissue. In addition, CRP and complement components act in concert to promote clearance of apoptotic cells, which prevents necrosis [43]. We have demonstrated that apoptotic cell death is an important mechanism in the process that leads to graft deterioration in OB after lung transplantation [44]. The exact role of CRP in our model of OB remains unresolved. It may be observed that local CRP has a promoting influence on the inflammatory component [45, 46] and also on allograft rejection.

## 5. Conclusions

This study documents CRP immunoreactivity in posttransplant OB. There are multiple factors leading to chronic lung allograft rejection. CRP expression may be a local response to inflammatory cytokines and may promote the inflammatory component in OB development.

## Abbreviations

OB: Obliterative bronchiolitis  
 CRP: C-reactive protein  
 $\alpha$ -SMA:  $\alpha$ -smooth muscle cell actin  
 SEM: Standard error  
 IL: Interleukine  
 TNF- $\alpha$ : Tumor necrosis factor- $\alpha$

## Acknowledgments

The authors would like to thank Sisko Litmanen and Pirkko Uhlback for excellent technical assistance. The work was supported by research grants from the Helsinki University Hospital Special Funds, the Finnish Anti-Tuberculosis Association Foundation, and the Tampere Tuberculosis Foundation.

## References

- [1] J. D. Christie, L. B. Edwards, P. Aurora, et al., "Registry of the international society for heart and lung transplantation: twenty-fifth official adult lung and heart/lung transplantation report-2008," *Journal of Heart and Lung Transplantation*, vol. 27, no. 9, pp. 957–969, 2008.
- [2] M. Estenne and M. I. Hertz, "Bronchiolitis obliterans after human lung transplantation," *American Journal of Respiratory and Critical Care Medicine*, vol. 166, no. 4, pp. 440–444, 2002.
- [3] M. B. Pepys and G. M. Hirschfield, "C-reactive protein: a critical update," *The Journal of Clinical Investigation*, vol. 111, no. 12, pp. 1805–1812, 2003.
- [4] J. Hurlimann, G. J. Thorbecke, and G. M. Hochwald, "The liver as the site of C-reactive protein formation," *Journal of Experimental Medicine*, vol. 123, no. 2, pp. 365–378, 1966.
- [5] A. E. Kuta and L. L. Baum, "C-reactive protein is produced by a small number of normal human peripheral blood lymphocytes," *Journal of Experimental Medicine*, vol. 164, no. 1, pp. 321–326, 1986.
- [6] K. Yasojima, C. Schwab, E. G. McGeer, and P. L. McGeer, "Human neurons generate C-reactive protein and amyloid P: upregulation in Alzheimer's disease," *Brain Research*, vol. 887, no. 1, pp. 80–89, 2000.
- [7] J. Krupinski, M. M. Turu, J. Martinez-Gonzalez, et al., "Endogenous expression of C-reactive protein is increased in active (ulcerated noncomplicated) human carotid artery plaques," *Stroke*, vol. 37, no. 5, pp. 1200–1204, 2006.
- [8] E. E. Diehl, G. K. Haines III, J. A. Radosovich, and L. A. Potempa, "Immunohistochemical localization of modified C-reactive protein antigen in normal vascular tissue," *American Journal of the Medical Sciences*, vol. 319, no. 2, pp. 79–83, 2000.
- [9] P. Calabró, J. T. Willerson, and E. T. H. Yeh, "Inflammatory cytokines stimulated C-reactive protein production by human coronary artery smooth muscle cells," *Circulation*, vol. 108, no. 16, pp. 1930–1932, 2003.
- [10] W. J. Jabs, E. Theissing, M. Nitschke, et al., "Local generation of C-reactive protein in diseased coronary artery venous bypass grafts and normal vascular tissue," *Circulation*, vol. 108, no. 12, pp. 1428–1431, 2003.
- [11] K. Yasojima, C. Schwab, E. G. McGeer, and P. L. McGeer, "Generation of C-reactive protein and complement components in atherosclerotic plaques," *American Journal of Pathology*, vol. 158, no. 3, pp. 1039–1051, 2001.
- [12] A. M. Wilson, J. D. Swan, H. Ding, et al., "Widespread vascular production of C-reactive protein (CRP) and a relationship between serum CRP, plaque CRP and intimal hypertrophy," *Atherosclerosis*, vol. 191, no. 1, pp. 175–181, 2007.
- [13] P. Calabro, D. W. Chang, J. T. Willerson, and E. T. H. Yeh, "Release of C-reactive protein in response to inflammatory cytokines by human adipocytes: linking obesity to vascular inflammation," *Journal of the American College of Cardiology*, vol. 46, no. 6, pp. 1112–1113, 2005.
- [14] J. M. Gould and J. N. Weiser, "Expression of C-reactive protein in the human respiratory tract," *Infection and Immunity*, vol. 69, no. 3, pp. 1747–1754, 2001.
- [15] Q. Dong and J. R. Wright, "Expression of C-reactive protein by alveolar macrophages," *Journal of Immunology*, vol. 156, no. 12, pp. 4815–4820, 1996.
- [16] C. Agustí, A. Rañó, M. Rovira, et al., "Inflammatory response associated with pulmonary complications in non-HIV immunocompromised patients," *Thorax*, vol. 59, no. 12, pp. 1081–1088, 2004.
- [17] N. J. M. Cano, C. Pichard, H. Roth, et al., "C-reactive protein and body mass index predict outcome in end-stage respiratory failure," *Chest*, vol. 126, no. 2, pp. 540–546, 2004.
- [18] C. Casals, A. Varela, M. L. F. Ruano, et al., "Increase of C-reactive protein and decrease of surfactant protein A in surfactant after lung transplantation," *American Journal of Respiratory and Critical Care Medicine*, vol. 157, no. 1, pp. 43–49, 1998.

- [19] M. H. Uusitalo, U.-S. Salminen, T. S. Ikonen, et al., "Alloimmune injury preceding airway obliteration in porcine heterotopic lung implants: a histologic and immunohistologic study," *Transplantation*, vol. 68, no. 7, pp. 970–975, 1999.
- [20] O. E. Päiväniemi, P. K. Maasilta, H. S. Alho, C. H. J. Wolff, and U.-S. Salminen, "Cyclooxygenase-2 expression in experimental post-transplant obliterative bronchiolitis," *Journal of Pathology*, vol. 204, no. 3, pp. 340–348, 2004.
- [21] L. M. Eerola, H. S. Alho, P. K. Maasilta, et al., "Matrix metalloproteinase induction in post-transplant obliterative bronchiolitis," *Journal of Heart and Lung Transplantation*, vol. 24, no. 4, pp. 426–432, 2005.
- [22] S. Shu, G. Ju, and L. Fan, "The glucose oxidase-DAB-nickel method in peroxidase histochemistry of the nervous system," *Neuroscience Letters*, vol. 85, no. 2, pp. 169–171, 1988.
- [23] P. K. Maasilta, T. L. S. Vainikka, H. S. Alho, and U.-S. Salminen, "Immune cells in a heterotopic lamb-to-pig bronchial xenograft model," *Transplant International*, vol. 18, no. 9, pp. 1100–1108, 2005.
- [24] L. Ramage, L. Proudfoot, and K. Guy, "Expression of C-reactive protein in human lung epithelial cells and upregulation by cytokines and carbon particles," *Inhalation Toxicology*, vol. 16, no. 9, pp. 607–613, 2004.
- [25] C. Casals, J. Arias-Díaz, F. Valiño, et al., "Surfactant strengthens the inhibitory effect of C-reactive protein on human lung macrophage cytokine release," *American Journal of Physiology*, vol. 284, no. 3, pp. L466–L472, 2003.
- [26] U.-S. Salminen, P. K. Maasilta, E. I. Taskinen, H. S. Alho, T. S. Ikonen, and A. L. J. Harjula, "Prevention of small airway obliteration in a swine heterotopic lung allograft model," *Journal of Heart and Lung Transplantation*, vol. 19, no. 2, pp. 193–206, 2000.
- [27] H. Luckraz, M. Goddard, K. McNeil, C. Atkinson, L. D. Sharples, and J. Wallwork, "Is obliterative bronchiolitis in lung transplantation associated with microvascular damage to small airways?" *Annals of Thoracic Surgery*, vol. 82, no. 4, pp. 1212–1218, 2006.
- [28] J. M. Tikkanen, M. Hollmén, A. I. Nykänen, J. Wood, P. K. Koskinen, and K. B. Lemström, "Role of platelet-derived growth factor and vascular endothelial growth factor in obliterative airway disease," *American Journal of Respiratory and Critical Care Medicine*, vol. 174, no. 10, pp. 1145–1152, 2006.
- [29] S. Garantziotis, S. M. Palmer, L. D. Snyder, et al., "Alloimmune lung injury induced by local innate immune activation through inhaled lipopolysaccharide," *Transplantation*, vol. 84, no. 8, pp. 1012–1019, 2007.
- [30] N. Qu, A. de Haan, M. C. Harmsen, F. G. M. Kroese, L. F. M. H. de Leij, and J. Prop, "Specific immune responses against airway epithelial cells in a transgenic mouse-trachea transplantation model for obliterative airway disease," *Transplantation*, vol. 76, no. 7, pp. 1022–1028, 2003.
- [31] K. Ohta, R. L. Mortenson, R. A. Clark, N. Hirose, and T. E. King Jr., "Immunohistochemical identification and characterization of smooth muscle-like cells in idiopathic pulmonary fibrosis," *American Journal of Respiratory and Critical Care Medicine*, vol. 152, no. 5, part 1, pp. 1659–1665, 1995.
- [32] W. J. Jabs, B. A. Lögering, P. Gerke, et al., "The kidney as a second site of human C-reactive protein formation in vivo," *European Journal of Immunology*, vol. 33, no. 1, pp. 152–161, 2003.
- [33] J. Steinhoff, G. Einecke, C. Niederstadt, et al., "Renal graft rejection or urinary tract infection? The value of myeloperoxidase, C-reactive protein, and  $\alpha$ 2-macroglobulin in the urine," *Transplantation*, vol. 64, no. 3, pp. 443–447, 1997.
- [34] D. Stolz, A. Stulz, B. Müller, A. Gratwohl, and M. Tamm, "BAL neutrophils, serum procalcitonin, and C-reactive protein to predict bacterial infection in the immunocompromised host," *Chest*, vol. 132, no. 2, pp. 504–514, 2007.
- [35] U.-S. Salminen, P. K. Maasilta, A. L. J. Harjula, H. M. Romanska, A. E. Bishop, and J. M. Polak, "Nitric oxide in the development of obliterative bronchiolitis in a heterotopic pig model," *Transplantation*, vol. 73, no. 11, pp. 1724–1729, 2002.
- [36] S. Norja, L. Nuutila, P. J. Karhunen, and S. Goebeler, "C-reactive protein in vulnerable coronary plaques," *Journal of Clinical Pathology*, vol. 60, no. 5, pp. 545–548, 2007.
- [37] L. P. Nicod, "Mechanisms of airway obliteration after lung transplantation," *Proceedings of the American Thoracic Society*, vol. 3, no. 5, pp. 444–449, 2006.
- [38] S. K. Venugopal, S. Devaraj, and I. Jialal, "Macrophage conditioned medium induces the expression of C-reactive protein in human aortic endothelial cells: potential for paracrine/autocrine effects," *American Journal of Pathology*, vol. 166, no. 4, pp. 1265–1271, 2005.
- [39] S. H. Yap, H. J. Moshage, B. P. C. Hazenberg, et al., "Tumor necrosis factor (TNF) inhibits interleukin (IL)-1 and/or IL-6 stimulated synthesis of C-reactive protein (CRP) and serum amyloid A (SAA) in primary cultures of human hepatocytes," *Biochimica et Biophysica Acta*, vol. 1091, no. 3, pp. 405–408, 1991.
- [40] H. S. Alho, P. K. Maasilta, A. L. Harjula, P. Hämmäinen, J. Salminen, and U.-S. Salminen, "Tumor necrosis factor- $\alpha$  in a porcine bronchial model of obliterative bronchiolitis," *Transplantation*, vol. 76, no. 3, pp. 516–523, 2003.
- [41] E. A. Kallio, K. B. Lemström, P. J. Häyry, U. S. Ryan, and P. K. Koskinen, "Blockade of complement inhibits obliterative bronchiolitis in rat tracheal allografts," *American Journal of Respiratory and Critical Care Medicine*, vol. 161, no. 4, part 1, pp. 1332–1339, 2000.
- [42] A. P. Sjöberg, L. A. Trouw, F. D. G. McGrath, C. E. Hack, and A. M. Blom, "Regulation of complement activation by C-reactive protein: targeting of the inhibitory activity of C4b-binding protein," *Journal of Immunology*, vol. 176, no. 12, pp. 7612–7620, 2006.
- [43] D. Gershov, S. Kim, N. Brot, and K. B. Elkon, "C-reactive protein binds to apoptotic cells, protects the cells from assembly of the terminal complement components, and sustains an antiinflammatory innate immune response: implications for systemic autoimmunity," *Journal of Experimental Medicine*, vol. 192, no. 9, pp. 1353–1364, 2000.
- [44] H. S. Alho, U.-S. Salminen, P. K. Maasilta, P. Pääkkö, and A. L. J. Harjula, "Epithelial apoptosis in experimental obliterative airway disease after lung transplantation," *Journal of Heart and Lung Transplantation*, vol. 22, no. 9, pp. 1014–1022, 2003.
- [45] V. Pasceri, J. T. Willerson, and E. T. H. Yeh, "Direct proinflammatory effect of C-reactive protein on human endothelial cells," *Circulation*, vol. 102, no. 18, pp. 2165–2168, 2000.
- [46] E. T. H. Yeh, H. V. Anderson, V. Pasceri, and J. T. Willerson, "C-reactive protein: linking inflammation to cardiovascular complications," *Circulation*, vol. 104, no. 9, pp. 974–975, 2001.